

PCTWORLD INTELLECTUAL PROPERTY ORGANIZATION
International Bureau

INTERNATIONAL APPLICATION PUBLISHED UNDER THE PATENT COOPERATION TREATY (PCT)

(51) International Patent Classification⁶ : A61K 49/00, 37/00, 37/14, 31/40, 31/555	A1	(11) International Publication Number: WO 95/24930 (43) International Publication Date: 21 September 1995 (21.09.95)
(21) International Application Number: PCT/US94/02639 (22) International Filing Date: 14 March 1994 (14.03.94) (71) Applicant: MASSACHUSETTS EYE & EAR INFIRMARY [US/US]; 243 Charles Street, Boston, MA 02114 (US). (72) Inventors: MILLER, Joan, W.; Massachusetts Eye & Ear Infirmary, Retina Service, 243 Charles Street, Boston, MA 02114 (US). GRAGOUDAS, Evangelos, S.; Massachusetts Eye & Ear Infirmary, Retina Service, 243 Charles Street, Boston, MA 02114 (US). (74) Agents: MURASHIGE, Kate, H. et al.; Morrison & Foerster, 2000 Pennsylvania Avenue, N.W., Washington, DC 20006 (US).		(81) Designated States: AU, CA, JP, KR, European patent (AT, BE, CH, DE, DK, ES, FR, GB, GR, IE, IT, LU, MC, NL, PT, SE). Published <i>With international search report.</i>
(54) Title: USE OF GREEN PORPHYRINS IN OCULAR DIAGNOSIS AND THERAPY (57) Abstract Photodynamic therapy of conditions of the eye characterized by unwanted neovasculation, such as macular degeneration, is effective using green porphyrins as photoactive agents. Green porphyrins are also effective in photodynamic therapy of pigmented tumors of the eye. In addition, green porphyrins serve as effective dyes in ocular angiography.		

FOR THE PURPOSES OF INFORMATION ONLY

Codes used to identify States party to the PCT on the front pages of pamphlets publishing international applications under the PCT.

AT	Austria	GB	United Kingdom	MR	Mauritania
AU	Australia	GE	Georgia	MW	Malawi
BB	Barbados	GN	Guinea	NE	Niger
BE	Belgium	GR	Greece	NL	Netherlands
BF	Burkina Faso	HU	Hungary	NO	Norway
BG	Bulgaria	IE	Ireland	NZ	New Zealand
BJ	Benin	IT	Italy	PL	Poland
BR	Brazil	JP	Japan	PT	Portugal
BY	Belarus	KE	Kenya	RO	Romania
CA	Canada	KG	Kyrgyzstan	RU	Russian Federation
CF	Central African Republic	KP	Democratic People's Republic of Korea	SD	Sudan
CG	Congo	KR	Republic of Korea	SE	Sweden
CH	Switzerland	KZ	Kazakhstan	SI	Slovenia
CI	Côte d'Ivoire	LI	Liechtenstein	SK	Slovakia
CM	Cameroon	LK	Sri Lanka	SN	Senegal
CN	China	LU	Luxembourg	TD	Chad
CS	Czechoslovakia	LV	Latvia	TG	Togo
CZ	Czech Republic	MC	Monaco	TJ	Tajikistan
DE	Germany	MD	Republic of Moldova	TT	Trinidad and Tobago
DK	Denmark	MG	Madagascar	UA	Ukraine
ES	Spain	ML	Mali	US	United States of America
FI	Finland	MN	Mongolia	UZ	Uzbekistan
FR	France			VN	Viet Nam
GA	Gabon				

-1-

USE OF GREEN PORPHYRINS
IN OCULAR DIAGNOSIS AND THERAPY

Technical Field

5 The invention is in the field of photodynamic
therapy, specifically related to ocular conditions. More
particularly, the invention concerns the use of green
porphyrins in photodynamic therapeutic treatment of
pigmented tumors and conditions characterized by unwanted
neovasculature in the eye. Green porphyrins are also
10 useful as dyes in ocular angiography.

Background Art

 Choroidal neovascularization leads to
hemorrhage and fibrosis, with resultant visual loss in a
number of eye diseases, including macular degeneration,
15 ocular histoplasmosis syndrome, myopia, and inflammatory
diseases. Age-related macular degeneration is the
leading cause of new blindness in the elderly, and
choroidal neovascularization is responsible for 80% of
the severe visual loss in patients with this diseases.
20 Although the natural history of the disease is eventual
quiescence and regression of the neovascularization
process, this usually occurs at the cost of sub-retinal
fibrosis and vision loss.

 Current treatment relies on occlusion of the
25 blood vessels using laser photocoagulation. However,
such treatment requires thermal destruction of the
neovascular tissue, and is accompanied by full-thickness
retinal damage, as well as damage to medium and large
choroidal vessels. Further, the subject is left with an
30 atrophic scar and visual scotoma. Moreover, recurrences
are common, and visual prognosis is poor.

-2-

Developing strategies have sought more selective closure of the blood vessels to preserve the overlying neurosensory retina. One such strategy is photodynamic therapy, which relies on low intensity light exposure of photosensitized tissues to produce photochemical effects. Photosensitizing dyes are preferentially retained in tumors and neovascular tissue, which allows for selective treatment of the pathologic tissue. As a result of the invention, PDT may be used to cause vascular occlusion in tumors by damaging endothelial cells, as well as a direct cytotoxic effect on tumor cells.

Photodynamic therapy of conditions in the eye characterized by neovascularization has been attempted over the past several decades using the conventional porphyrin derivatives such as hematoporphyrin derivative and Photofrin porfimer sodium. Problems have been encountered in this context due to interference from eye pigments. In addition, phthalocyanine has been used in photodynamic treatment.

A newer photosensitizer, a member of the group designated "green porphyrins", is in the class of compounds called benzoporphyrin derivatives (BPD). This photosensitizer has also been tested to some extent in connection with ocular conditions. For example, Schmidt, U. et al. described experiments using BPD for the treatment of Greene melanoma (a nonpigmented tumor) implanted into rabbit eyes and achieved necrosis in this context (IOVS (1992) 33:1253 Abstract 2802). Lin, C.P. et al. describe the measurement of kinetics and distribution in retinal and choroidal vessels by fluorescence imaging using a 458 nm line from an argon-ion laser to excite BPD (IOVS (1993) 34:1168 Abstract 2293). In addition, Lin, S.C. et al. described

-3-

photodynamic closure of choroidal vessels using BPD in
IOVS (1993) 34:1303 Abstract 2953.

The present applicants have described treating
choroidal neovascularization using BPD in several
5 abstracts published 15 March 1993 and incorporated herein
by reference. These abstracts include Schmidt-Erfurth,
U. et al. "Photothrombosis of Ocular Neovascularization
Using BPD"; Haimovici, R. et al. "Localization of
Benzoporphyrin Derivative Monoacid in the Rabbit Eye";
10 and Walsh, A.W. et al. "Photodynamic Therapy of
Experimental Choroidal Neovascularization Using BPD-MA."
All of the foregoing are published in IOVS (1993) 34:1303
as abstracts 256, 255 and 254, and Moulton, R.S. et al.
"Response of Retinal and Choroidal Vessels to
15 Photodynamic Therapy Using Benzoporphyrin Derivative
Monoacid", IOVS (1993) 34:1169 Abstract 58.

The green porphyrins offer advantages in their
selectivity for neovasculature and in their ability to
effect photodynamically mediated destruction of
20 nonpigmented tumors of the eye. Gonzales et al. reported
photodynamic therapy of pigmented melanomas in the eye
using phthalocyanine as a photoactive compound (Gonzales,
Y.H. et al. (IOVS (1993) 34:891 Abstract 949). The use
of BPD-MA in photodynamic treatment of the nonpigmented
25 Greene hamster melanoma in rabbit eyes was also described
by Schmidt-Erfurth, U. et al. in Ophthalmology (1994)
101:89-99. This report was presented in part at the ARVO
annual meeting in Sarasota, Florida, May 1992.

Disclosure of the Invention

30 The invention is directed to diagnosis and
treatment of certain conditions of the eye using
photodynamic methods and employing green porphyrins as
the photoactive compounds. The green porphyrins of the
invention are described in U.S. Patent Nos. 4,883,790;

-4-

4,920, 143; 5,095,030; and 5,171,749, the entire contents of which are incorporated herein by reference. These materials offer advantages of selectivity and effectiveness when employed in protocols directed to the destruction of unwanted neovasculature and pigmented tumors. They are also particularly effective as visualizing agents in angiography of ocular blood vessels. The visualization of the compounds is enhanced by their ability to fluoresce.

Accordingly, in one aspect, the invention is directed to a method to treat conditions of the eye characterized by unwanted neovasculature, which method comprises administering to a subject in need of such treatment an amount of a green porphyrin that will localize in said neovasculature; and irradiating the neovasculature with light absorbed by the green porphyrin.

In another aspect, the invention is directed to a method to treat pigmented tumors in the eye, which method comprises administering to a subject in need of such treatment an amount of a green porphyrin that will localize in said tumor; and irradiating the tumor with light absorbed by the green porphyrin.

In still another aspect, the invention is directed to a method to observe the condition of blood vessels in the eye, which method comprises administering to a subject comprising at least one eye for which said observation is desired an amount of green porphyrin which will provide an observable amount of green porphyrin in the blood vessels of said eye, permitting sufficient time to elapse so that an observable amount of said green porphyrin resides in the eyes; and observing the blood vessels in which the green porphyrin resides.

Brief Description of the Drawings

Figure 1 shows preferred forms of the green porphyrins useful in the methods of the invention.

Modes of Carrying Out the Invention

5 The methods of the claimed invention administering to a subject a green porphyrin, which is in the class of compounds called benzoporphyrin derivatives (BPD). A BPD is a synthetic chlorin-like porphyrin with a number of structural analogues, as shown in Figure 1.

10 Preferably, the green porphyrin is benzoporphyrin derivative mono-acid ring A (BPD-MA), which absorbs light at about 692 nm wavelength with improved tissue penetration properties. BPD-MA is lipophilic, a potent photosensitizer, and appears to be
15 phototoxic to neovascular tissues and tumors.

 In a preferred embodiment, the green porphyrin is prepared as a liposomal preparation or is coupled to a ligand that binds to a specific surface component of the neovasculature to improve even further its effectiveness
20 as a photosensitizer. Preferably, the ligand comprises an antibody or an immunologically reactive fragment thereof. The capacity for selective localization of a green porphyrin can also be improved by coupling to a carrier molecule that potentially delivers higher
25 concentrations of the green porphyrin to the target tissue.

 A carrier that is appropriate for clinical use is human low-density lipoprotein (LDL). Human LDL is a physiologic serum protein metabolized by cells via uptake
30 by high affinity receptors. LDL exhibits desirable characteristics as a selective carrier because LDL metabolism is increased in tumor cells. Neoplastic tissues and neovascularization have been shown to have increased numbers of LDL receptors. Further, by

-6-

increasing the partitioning of the green porphyrin into the lipoprotein phase of the blood, it appears to be delivered more efficiently to the target tissue.

Because of its lipophilicity and negative charge, green porphyrins strongly interact with lipoproteins. Most preferably, the green porphyrin is complexed with low density lipoprotein (LDL).

When injected intravenously, BPD-MA is cleared from the bloodstream with a half-life of about 10-30 minutes, with the highest tissue levels being reached in about three hours after administration by injection and declining rapidly in the first 24 hours. BPD-MA is cleared primarily via bile and feces (60%), with only 4% being cleared via the kidneys and urine. Thus, skin photosensitivity occurs with BPD-MA only transiently, with minimal reactivity after 24 hours in in vivo models.

The green porphyrin can be administered in any of a wide variety of ways, for example, orally, parenterally, or rectally. Parenteral administration, such as intravenous, intramuscular, or subcutaneous, is preferred. Intravenous injection is especially preferred.

The dose of green porphyrin can vary widely depending on the tissue to be treated; the physical delivery system in which it is carried, such as in the form of liposomes, or whether it is coupled to a target-specific ligand, such as an antibody or an immunologically active fragment.

It should be noted that the various parameters used for effective, selective photodynamic therapy in the invention are interrelated. Therefore, the dose should also be adjusted with respect to other parameters, for example, fluence, irradiance, duration of the light used in photodynamic therapy, and the time interval between administration of the dose and the therapeutic

-7-

irradiation. All of these parameters should be adjusted to produce significant damage to neovascular or tumor tissue without significant damage to the surrounding tissue or, on the other hand, to enable the observation of blood vessels in the eye without significant damage to the surrounding tissue. Typically, the dose of green porphyrin used is within the range of from about 0.1 to about 20 mg/kg, preferably from about 0.15-2.0 mg/kg, and even more preferably from about 0.25 to about 0.75 mg/kg.

Specifically, as the green porphyrin dose is reduced from about 2 to about 1 mg/kg, the fluence required to close choroidal neovascular tissue tends to increase, for example, from about 50 to about 100 Joules/cm².

After the photosensitizing green porphyrin has been administered, the choroidal neovascular tissue or tumor being treated or observed in the eye is irradiated at the wavelength of maximum absorbance of the green porphyrin, usually between about 550 and 695 nm. A wavelength in this range is especially preferred for enhanced penetration into bodily tissues.

As a result of being irradiated, the green porphyrin in its triplet state is thought to interact with oxygen and other compounds to form reactive intermediates, such as singlet oxygen, which can cause disruption of cellular structures. Possible cellular targets include the cell membrane, mitochondria, lysosomal membranes, and the nucleus. Evidence from tumor and neovascular models indicates that occlusion of the vasculature is a major mechanism of photodynamic therapy, which occurs by damage to endothelial cells, with subsequent platelet adhesion, degranulation, and thrombus formation.

The fluence during the irradiating treatment can vary widely, depending on type of tissue, depth of

target tissue, and the amount of overlying fluid or blood, but preferably varies from about 50-200 Joules/cm².

The irradiance typically varies from about 150-900 mW/cm², with the range between about 150-600 mW/cm² being preferred. However, the use of higher irradiances may be selected as effective and having the advantage of shortening treatment times.

The optimum time following green porphyrin administration until light treatment can vary widely depending on the mode of administration; the form of administration, such as in the form of liposomes or as a complex with LDL; and the type of target tissue. As a specific example, a time interval of 1-20 minutes is often appropriate for retinal neovascular tissue, about 120 minutes is allowed for choroidal neovascular tissue, and up to about three hours may be allowed for tumors. Thus, effective vascular closure generally occurs at times in the range of about one minute to about three hours following administration of the green porphyrin.

The time of light irradiation after administration of the green porphyrin may be important as one way of maximizing the selectivity of the treatment, thus minimizing damage to structures other than the target tissues. For a primate, it is believed that the green porphyrin begins to reach the retinal vasculature by about 7-15 seconds following administration. Typically, the green porphyrin persists for a period of about 5-15 minutes, depending on the dose given. Treatment within the first five minutes following administration of the green porphyrin should generally be avoided to prevent undue damage to retinal vessels still containing relatively high concentrations of the green porphyrin.

-9-

Clinical examination and fundus photography typically reveal no color change immediately following photodynamic therapy, although a mild retinal whitening occurs in some cases after about 24 hours. Closure of choroidal neovascularization, however, is preferably confirmed histologically by the observation of damage to endothelial cells. Vacuolated cytoplasm and abnormal nuclei can become apparent as early as 1-2 hours following photodynamic therapy, with disruption of neovascular tissue typically becoming more apparent by about 24 hours after light treatment. Associated damage to the retinal pigment epithelium (RPE), pyknotic nuclei in the outer nuclear layer, and loss of photoreceptors may also be observed. However, the inner retina usually appears relatively undamaged, as shown by control studies using photodynamic therapy with BPD-MA on a normal retina and choroid showing no damage to large choroidal and retinal vessels.

Closure can usually be observed angiographically by about 40 seconds to a minute in the early frames by hypofluorescence in the treated areas. During the later angiographic frames, a corona of hyperfluorescence begins to appear and then fills the treated area, possibly representing leakage from the adjacent choriocapillaris through damaged retinal pigment epithelium in the treated area. Large retinal vessels in the treated area perfuse following photodynamic therapy, but tend to demonstrate late staining.

Minimal retinal damage is generally found on histopathologic correlation and is dependent on the fluence and the time interval after irradiation that the green porphyrin is administered. Histopathologic examination usually reveals vessel remnants in the area of choroidal neovascular tissue, but the retinal vessels typically appear normal. Further, there is no indication

-10-

of systemic toxicity, and cutaneous photosensitization does not appear to develop.

As a result of the invention, photodynamic therapy can be used more selectively, relying on the low intensity light exposure of green porphyrins that have become localized within vascular tissue. Complications, such as serous detachment and hemorrhage, are not noted with the invention. Thus, photodynamic therapy with a green porphyrin appears to have broad application to clinical ophthalmology in treating such diseases as age-related macular degeneration, neovascular glaucoma, and persistent disc neovascularization in diabetic retinopathy.

Photodynamic therapy using a green porphyrin can also be used advantageously to treat not only nonpigmented tumors, but also pigmented intraocular tumors such as pigmented choroidal melanomas, and other pigmented tumors of the choroid, retina, iris or cornea. The administered green porphyrin accumulates within the neoplastic lesion and, upon localized light exposure at an appropriate wavelength, the tumor tissue is thought to be irreversibly damaged by the interaction with active molecular species like singlet oxygen and other radicals induced by photoactivated dye molecules. Maximal efficiency in tumor destruction, combined with minimal irritation to adjacent physiological structures is a major benefit in the treatment of intraocular malignancies, in particular, choroidal tumors, which are in close contact with sensitive neuronal and vascular structures.

Light microscopic evaluation of tumors that have not been treated with photodynamic therapy show a mass of polygonal cells. Cell nuclei are typically vesicular with prominent nucleoli, and mitotic figures are scattered throughout the microscopic field. Tumors

-11-

typically exhibit many thin-walled blood vessels, which are cylindrical in shape, are lined with intact endothelial cells, and contain few erythrocytes.

After photodynamic therapy with a green porphyrin, however, tumor blood vessels become dilated and densely packed with erythrocytes. The tumor demonstrates clotted erythrocytes within the vascular lumina. Several days later, homogeneous necrosis is typically observable throughout the lesion. The tumor cells begin to exhibit hyperchromatic nuclei and loss of cytoplasmic features. Further, vascular structures show disintegration and endothelial cell loss.

In treating tumors, the green porphyrin dosage administered may vary widely depending on other parameters, as described above but, preferably, is within the range of 0.5 to 3 mg/kg. The radiant exposure can also range widely, depending on the pigmentation and size of the tumor, but typically is in the range from about 60 to about 2600 J/cm². The level of light exposure is of particular interest with respect to the time duration of the treatment.

In addition, green porphyrin can be used to observe the condition of blood vessels in the either, either alone or used in concert with other dyes such as fluorescein or indocyanine green, as described above to follow the progress of destruction choroidal neovascular or tumor tissue. In such angiographic systems, a sufficient amount of green porphyrin is administered to produce an observable fluorescent emission when excited by light, preferably light having a wavelength in the range of about 550-700 nm. Images are recorded by illuminating the eye with light in the excitation wavelength range and detecting the amount of fluorescent light emitted at the emission wavelength. A preferred camera, which both emits and receives light in the 550-

-12-

700 nm range, is the TopCon 50VT camera in the Ophthalmic Imaging System (Ophthalmic Imaging System Inc., 221 Lathrop Way, Suite 1, Sacramento CA). An alternative camera is the TopCon camera TRC 50IA connected to the
5 TopCon Imagenet System (TopCon America Corporation, 65 West Century Road, Taramus NJ).

In a preferred observation method of the invention, the green porphyrin is administered, preferably by intravenous injection of a bolus followed
10 by a saline flush. The green porphyrin typically reaches the retinal vasculature in about 7-15 seconds, and the early angiographic frames are recorded after the first 20 seconds, one every 3-5 seconds. Additional frames are taken periodically for about two hours. A typical
15 protocol might call for the image to be recorded at about 40 seconds, then at 50 seconds, 60 seconds, two minutes, 5 minutes, 10 minutes, 20 minutes, 40 minutes, 60 minutes, and two hours.

A camera is usually used to collect the emitted
20 fluorescent light, digitize the data, and store it for later depiction on a video screen, as a hard paper copy, or in connection with some other imaging system. While a film recording device may be used when additional dyes such as fluorescein are being used in combination with
25 the green porphyrin, a CCD camera (video recording device) is preferable as being able to capture emissions at higher wavelengths, thus producing greater tissue penetration. As a result, one can obtain more sophisticated information regarding the pattern and
30 extent of vascular structures in different ocular tissue layers, giving the ability to detect the "leakiness" that is characteristic of new or inflamed blood vessels. Further, it is preferable to use a camera that is capable of providing the excitation light, appropriately filtered
35 to deliver only light of the desired excitation

-13-

wavelength range, and then to capture the emitted, fluorescent light with a receiving device, appropriately filtered to receive only light in the desired emission wavelength range.

5 The following examples are to illustrate but not to limit the invention.

Example 1

Control of Experimental Choroidal Neovascularization

Using PDT with BPD-MA/LDL at Low Irradiance

10 Cynomolgus monkeys weighing 3-4 kg were anesthetized with an intramuscular injection of ketamine hydrochloride (20 mg/kg), diazepam (1 mg/kg), and atropine (0.125 mg/kg), with a supplement of 5-6 mg/kg of ketamine hydrochloride as needed. For topical
15 anesthesia, proparacaine (0.5%) was used. The pupils were dilated with 2.5% phenylephrine and 0.8% tropicamide.

 Choroidal neovascularization was produced in the eyes of the monkeys using a modification of the Ryan
20 model, in which burns are placed in the macula, causing breaks in Bruch's membrane, with a Coherent Argon Dye Laser #920, Coherent Medical Laser, Palo Alto, CA (Ohkuma, H. et al. Arch. Ophthalmol. (1983) 101:1102-1110; Ryan, S.J. Arch Ophthalmol (1982) 100:1804-1809).
25 Initially, a power of 300-700 mW for 0.1 seconds was used to form spots of about 100 μ m, but improved rates of neovascularization were obtained with 50 μ spots formed using a power of about 300-450 mW for 0.1 second.

 The resulting choroidal neovascularizations
30 were observed by (1) fundus photography (using a Canon Fundus CF-60Z camera, Lake Success, Long Island, N.Y.); (2) by fluorescein angiography (for example, by using about 0.1 ml/kg body weight of 10% sodium fluorescein via

-14-

saphenous vein injection); and (3) histologic examination by light and electron microscopy.

Immediately before use, BPD-MA was dissolved in dimethyl sulfoxide (Aldrich Chemical Co., Inc., Milwaukee, WI) at a concentration of about 4 mg/ml. Dulbeccos phosphate buffered salt solution (Mediatech, Washington, D.C.) was then added to the stock to achieve a final BPD concentration of 0.8 mg/ml. Human low-density-lipoprotein (LDL) prepared from fresh frozen plasma was added at a ratio of 1:2.5 mg BPD-MA:LDL. The green porphyrin dye and dye solutions were protected from light at all times. After mixing, the dye preparation was incubated at 37° for 30 minutes prior to intravenous injection. The monkeys were then injected intravenously via a leg vein with 1-2 mg/kg of the BPD-MA complexed with LDL over a five-minute period, followed by a flush of 3-5 cc of normal saline.

Following this intravenous injection, the eyes of the monkeys were irradiated with 692 nm of light from an argon/dye laser (Coherent 920 Coherent Medical Laser, Palo Alto, CA), using a Coherent LDS-20 slit lamp. The standard fiber was coupled to larger 400 μ m silica optical fiber (Coherent Medical Laser, Pal Alto, CA) to allow larger treatment spots as desired. Seventeen (17) areas of choroidal neovascularization were treated using a 1250 μ m spot. Treatment spot sizes were confirmed at the treatment plane using a Dial caliper micrometer. Some areas of choroidal neovascularization were treated with several adjacent treatment spots to treat the whole area of choroidal neovascularization. One large choroidal neovascular membrane was treated with photodynamic therapy to the nasal half only.

The photodynamic irradiation treatments were carried out with a plano fundus contact lens (OGFA, Ocular Instruments, Inc., Bellvue, MA). Power was

-15-

verified at the cornea by a power meter (Coherent Fieldmaster, Coherent, Auburn, CA). The fluence at each treatment spot was 50, 75, 100 or 150 Joules/cm².

Initially, the irradiance was set at 150 mW/cm² to avoid any thermal effect but, as the experiment proceeded, the irradiance was increased to 300 mW/cm² or 600 mW/cm² to reduce the treatment duration time. The time interval between injection of the green porphyrin dye and the treatment irradiating step ranged from about 1 to about 81 minutes.

A number of different combinations of parameter values were studied and are summarized below in Table 1:

TABLE 1 - IRRADIANCE AT 150 mW/cm²

	Number of CNV Treated	Dye dose (mg/kg)	Fluence (J/cm ²)	Dura- tion of Treat- ment (mins)	Time after Injec- tion (mins)	Closure by Angio- graphy
15	2	2	50	5.6	18, 38	2/2
	1	2	75	8.3	81	1/1
	1	2	100	11.2	22	1/1
20	2	1	50	5.6	5, 30	0/2
	3	1	100	11.2	1, 2 and 5	3/3
	4	1	150	16.6	14-43	3/4

"Dye only" controls, which were exposed to dye but not to laser light, were examined in the areas of normal retina/choroid. Areas of choroidal neovascularization were examined angiographically and histologically. "Light only" controls were not performed, since the irradiances used for photodynamic therapy were well below the levels used for clinical

-16-

laser photocoagulation. (In a related experiment, a minimally detectable lesion using "light-only" required an irradiance of 37 W/cm², about 100 times the light levels used for photodynamic therapy.)

5 Following photodynamic therapy, the monkeys were returned to an animal care facility. No attempt was made to occlude the animals' eyes, but the room in which they were housed was darkened overnight.

10 The condition of the choroidal neovasculature was followed by fundus photography, fluorescein angiography, and histologic examination. In particular, the eyes of the monkeys were examined by fluorescein angiography acutely and at 24 hours after the photodynamic therapy was given. In some cases, follow-up
15 by fluorescein angiography was performed at 48 hours and at one week, until the eyes were harvested and the animals killed at the following time points: acutely, at 24 hours, 48 hours, and 8 days following photodynamic therapy. Animals were sacrificed with an intravenous
20 injection of 25 mg/mg Nembutal.

 To perform the histologic examination, all eyes were enucleated under deep anesthesia and fixed overnight in modified Karnovsky's fixative, and then transferred to 0.1M phosphate buffer, pH 7.2 at 4°C. Both light
25 microscopy and electron microscopy were used for these studies. For light microscopy, tissue samples were dehydrated, embedded in epon and serially sectioned at one micron. The sections were stained with toluidine blue and examined with an Olympus photomicroscope. For
30 electron microscopy, tissue samples were post-fixed in 2% osmium tetroxide and dehydrated in ethanol. Sections were stained with uranyl acetate in methanol, stained with Sato's lead stain, and examined with a Philips #CM 10 transmission electron microscope.

-17-

Using the low irradiance level of 150 mW/cm² to minimize any thermal component of the treatment, green porphyrin doses of 1-2 mg/kg of BPD-MA/LDL, and fluences of 50-150 Joules/cm², choroidal neovascularization was effectively closed. Using the higher 2 mg/kg dose effectively closed choroidal neovascularizations at even the lowest 50 Joules/cm² fluence. When the green porphyrin dose was decreased to 1 mg/kg of BPD-MA/LDL to minimize damage to surrounding tissues, the fluence required to effectively close choroidal neovascular tissue increased to 100 Joules/cm². At 100 and 150 Joules/cm², the treated choroidal neovascular tissue was angiographically closed, as shown by hypofluorescence in the area of treatment.

Prior to photodynamic therapy, the areas of choroidal neovascularization exhibited a gray sub-retinal elevation that leaked profusely on fluorescein angiography. There was no apparent color change in the treated areas either during or immediately after photodynamic treatment. However, 24 hours after the irradiating step, there was mild retinal whitening in the treated areas.

Further fluorescein angiography showed hypofluorescence in the treated areas, with no apparent filling of the associated neovascular tissues. Retinal vessels within the treated areas were perfused, but stained later. A hyperfluorescent rim at the border of the treated area was apparent in the later frames of the angiograph, and the rim then progressed to fill the treated area. Although mild staining of retinal vessels was noted angiographically, no complications, such as serous retinal detachment or hemorrhage, were noted.

On histopathologic examination of the 2 mg/kg dose samples, there was marked disruption of the treated choroidal neovascular tissue with disrupted endothelial

-18-

cells. The choriocapillaris was also occluded. Although large choroidal vessels were unaffected, extravasated red blood cells were noted in the choroid. Retinal pigment epithelium (RPE) damage was noted as well with vacuolated cells, with the outer nuclear layer demonstrating pyknotic nuclei and disrupted architecture. No histologic abnormality of the retinal vessels was seen.

Histopathologic examination of the 1 mg/kg dose samples showed damage to endothelial cells in the choroidal neovascular tissue, with abnormal nuclei and disrupted cytoplasm in the endothelial cells. The lumens of the vessels in the choroidal neovascular tissue were occluded by fibrin acutely and were closed by 24 hours after treatment. Closure of the choriocapillaris was also noted. At 24 hours, the retinal pigment epithelium (RPE) appeared abnormal with vacuolated cytoplasm. Pyknotic nuclei in the inner and outer layer indicated damage secondary to the laser injury used to induce the neovascularization in this model. Retinal vessels appeared to be undamaged.

Choroidal neovascular tissue that was treated and followed for eight days showed persistent closure, as shown by hypofluorescence in the early frames of the angiogram. Histologically, the treated areas demonstrated degraded vessel lumens empty of debris. The choriocapillaris was sparse but patent in the treated area. In contrast, areas of choroidal neovascularization not treated by photodynamic therapy demonstrated branching capillaries between Bruch's membrane and the outer retina.

No adverse effects of photodynamic therapy with the green porphyrin were noted. There was no associated serous retinal detachment, retinal or sub-retinal hemorrhage, or post-treatment inflammation. Further, no adverse systemic effects of the dye administration were

-19-

noted. However, the low irradiance forced treatment times to be long--about 16.6 minutes to yield 150 Joules/cm².

Example 2

5 Control of Experimental Choroidal Neovascularization Using PDT with BPD-MA/LDL at Higher Irradiances

To make clinical treatments shorter, additional experiments were performed using higher irradiance values. Experience with higher irradiance indicated that
 10 no thermal damage would take place with irradiances as high as 1800 mW/cm². Moulton et al., "Response of Retinal and Choroidal Vessels to Photodynamic Therapy Using Benzoporphyrin Derivative Monoacid", IOVS 34, 1169 (1993), Abstract 2294-58. Therefore, irradiances of 300
 15 mW/cm² and 600 mW/cm² were also used to treat choroidal neovascular tissue in accordance with the procedures described in Example 1. The results showed that shortened treatment times effectively closed the choroidal neovascular tissue, as indicated below in Table
 20 2.

TABLE 2 - IRRADIANCE OVER 150 mW/cm²

	Number of CNV Trea- ted	Dye dose (mg/ kg)	Flu- ence (J/ cm ²)	Irra- diance (mW/ cm ²)	Dura- tion of Treat- ment (mins)	Time after Injec- tion (mins)	Clos- ure by Angio- graphy
25	2	1	150	300	8.3	5, 53	2/2
	2	1	150	600	4.7	22, 69	2/2

Occlusion of the choroidal neovascular tissue and subjacent choriocapillaris was observed, as well as
 30 damage to the retinal pigment epithelium and outer retina.

Example 3Control of Experimental Choroidal Neovascularization
Using PDT with BPD-MA Liposomes

5 The following experiment of photodynamic
therapy using a liposomal preparation of BPD-MA was
conducted to determine the optimal time interval after
intravenous injection as a bolus of the BPD-MA over about
20 seconds, followed by a 3-5 cc saline flush, to begin
the irradiating step. Choroidal neovascularization in
10 cynomolgus monkeys was treated to demonstrate efficacy of
the photodynamic therapy. Normal choroid tissue was
treated to assess relative damage to adjacent tissues.

The monkeys were initially injected with a
green porphyrin dose of 1 mg/kg. At predetermined time
15 intervals following this injection, the eyes of the
monkeys were irradiated with an irradiance of 600 mW/cm²,
and a fluence of 150 J/cm². The irradiating light was
from an argon/dye laser (Coherent 920 Coherent Medical
Laser, Palo Alto, CA) equipped with a 200 micron fiber
20 adapted through a LaserLink (Coherent Medical Laser) and
a split lamp delivery system (Coherent). Other than
these differences, the eye membranes were treated in the
same manner as described in Example 1. All areas of
treated choroidal neovasculture for all time points
25 after the liposomal BPD-MA injection showed whitening of
the retina and early hypofluorescence on fluorescein
angiography when measured one week after treatment. On
histology, there was evidence of partial closure of
choroidal neovasculture at the early time points, no
30 effect at mid-time points, and more effective closure at
late irradiation time points, e.g., at 80 and 100
minutes.

The normal choroid treated with the same
parameters showed whitening of the retina, early
35 hypofluorescence at all time points, and histologic

-21-

evidence of choroicapillaris (c-c) accompanied by damage to the choroid and retina, particularly at early time points.

Example 4

5 Using PDT with BPD-MA Liposomes at Lower Green Porphyrin Doses

Using the general procedure of Example 1, additional experiments were performed using the intravenous injection of liposomal BPD-MA at doses of
10 0.25, 0.5 and 1 mg/kg. Photodynamic therapy was performed with an irradiance of 600 mW/cm², a fluence of 150 J/cm², and a treatment duration of four minutes, nine seconds.

The effects of treatment were assessed by
15 fundus photography and fluorescein angiography, and then confirmed by light and electron microscopy. Photodynamic therapy of normal choroid tissue demonstrated the effect on adjacent structures, such as the retina, while the treatment of choroid neovascular tissue demonstrated
20 efficacy.

Table 3 below describes the lesions produced on normal choroids by administration of 0.5 mg/kg BPD-MA at time points ranging from 5 to 60 minutes:

TABLE 3 - 0.5 mg/kg, NORMAL CHOROID

25	<u>Time after</u> <u>injection</u> <u>(min)</u>	<u>Fluorescein</u> <u>Angiography</u>	<u>Histology</u>
30	5	Hypofluorescence	c-c and large choroidal vessel closure; outer and inner retina damage.
35	20	Hypofluorescence; retinal vessels - normal	cc closure; damage to outer retina

-22-

	40	Mild early hypofluorescence	cc open (not center of lesion); outer retina damage
5	60	Early hypofluorescence; less than the 20-minute lesion described above	cc closed; outer retina damage; inner retina fairly good.

When 0.5 mg/kg BPD-MA was also used to treat choroidal neovascularity under the same conditions, marked hypofluorescence corresponding to closure of choroid neovascularity was exhibited in areas irradiated at times of 5, 20 and 40 minutes after injection. When 50 minutes after injection were allowed to elapse before photodynamic irradiation was begun, there was less hypofluorescence and presumably less effective closure.

The study was then repeated with the green porphyrin dose decreased to 0.25 mg/kg. Table 4 below describes the lesions produced on normal choroids by treatments with 0.25 mg/kg, 600 mW/cm², and 150 J/cm² at time points ranging from 5 to 60 minutes:

TABLE 4 - 0.25 mg/kg, NORMAL CHOROID

	<u>Time after injection (min)</u>	<u>Fluorescein Angiography</u>	<u>Histology</u>
25	10	Early hypofluorescence	c-c closure; choroidal vessel - normal; RPE damaged; retinal vessels - normal; mild damage to outer retina
30	20	Early hypofluorescence	Same as 10-minute lesion above
35	40	Faint early hypofluorescence; late staining	Patchy cc closure; less damage to RPE and outer retina

-23-

60 Not demonstrated No effect on cc;
mild vacuolization
of RPE

5 When the above study was repeated using the
same green porphyrin dose of 0.25 mg/kg and irradiance of
600 mW/cm², but with a reduced fluence of 100 J/cm², the
same angiographic and histologic pattern was exhibited as
described above. However, cc was open in the 40-minute
lesion.

10 In the last portion of these experiments, a
green porphyrin dose of 0.25 mg/kg was used to treat
experimental choroidal neovascularization with an
irradiance of 600 mW/cm² and a fluence of 150 J/cm² at
elapsed time points ranging from 5 to 100 minutes. This
15 combination of conditions caused effective cc closure
with only minimal damage to the outer retina. The
results are shown in Table 5 below:

TABLE 5 - 0.25 mg/kg, PDT over CNV

	<u>Time after injection (min)</u>	<u>Fluorescein Angiography</u>	<u>Histology</u>
20	5	Early hypofluorescence	Partially closed CNV; c-c closed; damage to inner retina
25	20	Early hypofluorescence; less than the 5- minute lesion	CNV - open vessel, fibrin and clots; inner retina looks fine
30	30	Some hypofluorescence next to CNV	Minimal effect on CNV
35	40	Hypofluorescence; questionable change compared to previous reaction	Minimal effect on CNV

-24-

	60	Hypofluorescence	Minimal effect on CNV
5	80	Hypofluorescence	Partial closure of CNV; retina over CNV looks intact
	100	Hypofluorescence	CNV partially closed

Thus, fluorescein angiography and histopathology in the above series of experiments demonstrated early hypofluorescence at early time points. Further, the histopathology study showed partial CNV closure at all time points after injection using 80 and 100 minutes as the post-injection interval before the irradiating treatment.

In summary, acceptable destruction of choroidal neovascular tissue at all tested doses of BPD-MA was shown by fluorescein angiography and histology. However, the lower doses appeared to increase selectivity, as assessed by treatment of a normal choroid. Effective choriocapillaris closure in normal choroids with minimal retinal damage was produced by irradiating at a time about 10 minutes, 20 seconds after injection of the green porphyrin at a dose of 0.25 mg/kg. By adjusting the dose, the time of irradiation after green porphyrin injection, and fluence, one can improve even further the selectivity of the green porphyrin. However, the liposomal preparation of BPD-MA was clearly demonstrated to be a potent photosensitizer.

-25-

We claim:

1. A method to treat conditions of the eye characterized by unwanted neovasculation, which method comprises:
 - 5 a. administering to a subject in need of such treatment an amount of a green porphyrin sufficient to permit an effective amount to localize in said neovasculation;
 - 10 b. permitting sufficient time to elapse to allow an effective amount of said green porphyrin to localize in said neovasculation; and
 - c. irradiating neovasculation with light absorbed by the green porphyrin.
- 15 2. The method of claim 1 wherein the neovasculation is choroidal neovasculation.
3. The method of claim 1 wherein the green porphyrin is of formula (3) or (4).
4. The method of claim 3 wherein the green
20 porphyrin is a BPD.
5. The method of claim 4 wherein the BPD is BPD-MA.
6. The method of claim 1 wherein said green porphyrin is complexed with low-density lipoprotein.
- 25 7. The method of claim 1 wherein said green porphyrin is contained in a liposomal preparation.

-26-

8. The method of claim 1 wherein said green porphyrin is coupled to a ligand which binds specifically a surface component of the neovasculature.

5 9. The method of claim 8 wherein said ligand comprises an antibody or an immunologically reactive fragment thereof.

10. A method to treat pigmented tumors in the eye, which method comprises:

- 10 a. administering to a subject in need of such treatment an amount of a green porphyrin sufficient to permit an effective amount to localize in said neovasculature;
- 15 b. permitting sufficient time to elapse to allow an effective amount of said green porphyrin to localize in said tumor; and
- c. irradiating tumor with light absorbed by the green porphyrin.

11. The method of claim 9 wherein the tumor is choroidal tumor.

20 12. The method of claim 10 wherein said green porphyrin is of formula (3) or (4).

13. The method of claim 12 wherein said green porphyrin is a BPD.

25 14. The method of claim 13 wherein said BPD is BPD-MA.

15. The method of claim 10 wherein said green porphyrin is complexed with low-density lipoprotein.

-27-

16. The method of claim 10 wherein said green porphyrin is contained in a liposomal preparation.

17. The method of claim 10 wherein said green porphyrin is coupled to a ligand which binds specifically
5 a surface component of the tumor.

18. The method of claim 17 wherein said ligand comprises an antibody or an immunologically reactive fragment thereof.

19. A method to observe the condition of blood
10 vessels in the eye, which method comprises:

- a. administering to a subject comprising at least one eye for which said observation is desired an amount of green porphyrin which will provide an observable amount of
15 green porphyrin in the blood vessels of said eye;
- b. permitting sufficient time to elapse so that an observable amount of said green porphyrin resides in the blood vessels of
20 the eye; and
- c. observing the blood vessels in which said green porphyrin resides.

20. The method of claim 19 wherein said green porphyrin is of formula (3) or (4).

21. The method of claim 20 wherein said green
25 porphyrin is a BPD.

22. The method of claim 21 wherein said BPD is BPD-MA.

-28-

23. The method of claim 19 wherein said green porphyrin is complexed with low-density lipoprotein.

24. The method of claim 19 wherein said green porphyrin is contained in a liposomal preparation.

5 25. The method of claim 19 wherein said green porphyrin is coupled to a ligand which binds specifically a surface component of the tumor.

10 26. The method of claim 25 wherein said ligand comprises an antibody or an immunologically reactive fragment thereof.

1 / 1

FIG. 1-1

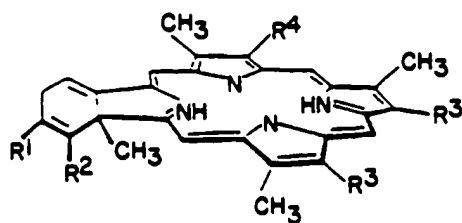

FIG. 1-2

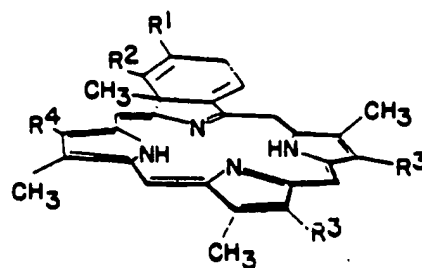

FIG. 1-3

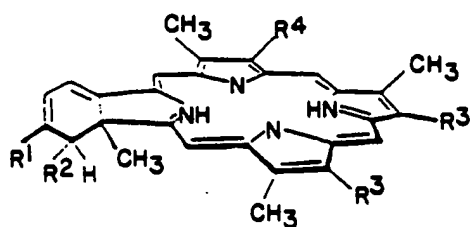

FIG. 1-4

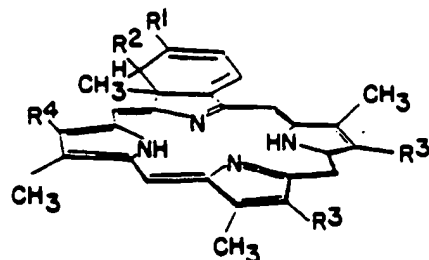

FIG. 1-5

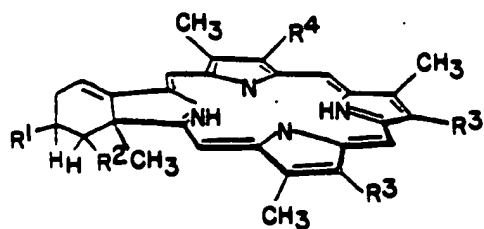

FIG. 1-6



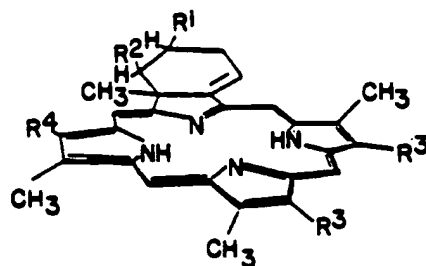

INTERNATIONAL SEARCH REPORT

International application No.
PCT/US94/02639

A. CLASSIFICATION OF SUBJECT MATTER

IPC(6) :A61K 49/00, 37/00, 37/14, 31/40, 31/555,

US CL :424/7.1; 514/6, 12, 185, 410, 912

According to International Patent Classification (IPC) or to both national classification and IPC

B. FIELDS SEARCHED

Minimum documentation searched (classification system followed by classification symbols)

U.S. : 424/7.1; 514/6, 12, 185, 410, 912

Documentation searched other than minimum documentation to the extent that such documents are included in the fields searched

Electronic data base consulted during the international search (name of data base and, where practicable, search terms used)
Please See Extra Sheet.

C. DOCUMENTS CONSIDERED TO BE RELEVANT

Category*	Citation of document, with indication, where appropriate, of the relevant passages	Relevant to claim No.
X	INVESTIGATIVE OPHTHALMOLOGY AND VISUAL SCIENCE, Volume 34, issued 1993, S.C. Lin et al., "Photodynamic Closure of Choroidal Vessels Using Benzoporphyrin Derivative", page 1303, see abstract no. 2953	1, 2, 4-11, 13-18
X	INVESTIGATIVE OPHTHALMOLOGY AND VISUAL SCIENCE, Volume 34, issued 1993, A.W. Walsh et al., "Photodynamic Therapy of Experimental Choroidal Neovascularization Using Benzoporphyrin Derivative Monoacid", page 1303, see abstract no. 2954	1, 2, 4-11, 13-18

☒ Further documents are listed in the continuation of Box C. ☐ See patent family annex.

* Special categories of cited documents:	*T	later document published after the international filing date or priority date and not in conflict with the application but cited to understand the principle or theory underlying the invention
A document defining the general state of the art which is not considered to be of particular relevance	*X*	document of particular relevance; the claimed invention cannot be considered novel or cannot be considered to involve an inventive step when the document is taken alone
E earlier document published on or after the international filing date	*Y*	document of particular relevance; the claimed invention cannot be considered to involve an inventive step when the document is combined with one or more other such documents, such combination being obvious to a person skilled in the art
L document which may throw doubts on priority claim(s) or which is cited to establish the publication date of another citation or other special reason (as specified)	*Z*	document member of the same patent family
O document referring to an oral disclosure, use, exhibition or other means		
P document published prior to the international filing date but later than the priority date claimed		

Date of the actual completion of the international search

22 MARCH 1994

Date of mailing of the international search report

31 MAR 1995

Name and mailing address of the ISA/US
Commissioner of Patents and Trademarks
Box PCT
Washington, D.C. 20231

Authorized officer

GARY E. HOLLINDEN

Facsimile No. (703) 305-3230

Telephone No. (703) 308-1235

INTERNATIONAL SEARCH REPORT

International application No.
PCT/US94/02639

C (Continuation). DOCUMENTS CONSIDERED TO BE RELEVANT		
Category*	Citation of document, with indication, where appropriate, of the relevant passages	Relevant to claim No.
X	INVESTIGATIVE OPHTHALMOLOGY AND VISUAL SCIENCE, Volume 34, issued 1993, C.P. Lin et al., "Measurement of BPD Photosensitizer Kinetics in Retinal and Choroidal Vessels by Fluorescence Imaging", page 1168, see abstract no. 2293.	19, 21-26
X	INVESTIGATIVE OPHTHALMOLOGY AND VISUAL SCIENCE, Volume 33, issued 1992, U. Schmidt et al., "Photosensitizing Potency of Benzoporphyrin Derivative (BPD) Associated with Human Low Density Lipoprotein (LDL)", page 1253, see abstract no. 2802.	1, 2, 4-11, 13-18
X	INVESTIGATIVE OPHTHALMOLOGY AND VISUAL SCIENCE, Volume 34, issued 1993, W. Schmidt-Erfurth et al., "Photothrombosis of Ocular Neovascularization Using Benzoporphyrin Derivative (BPD)", page 1303, see abstract no. 2956.	1, 2, 4-11, 13-18
X	US, A, 5,214,036 (Allison et al.) 25 May 1993, see column 12, lines 18-32, column 3, lines 27-44.	1, 2, 4-11, 13-19, 21-26
Y	US, A, 5,171,749 (Levy et al.) 15 December 1992, see column 15 line 55 - column 16, line 2.	1, 2, 4-11, 13-19, 21-26
A	BIOORGANIC & MEDICINAL CHEMISTRY LETTERS, Volume 3, Number 12, Issued 1993, (Great Britain), R.K. Pandey et al., "Efficient Synthesis of New Classes of Regiochemically Pure Benzoporphyrin Derivatives", pages 2615-2618, see page 2615.	1, 2, 4-11, 13-18
X	Ophthalmology, Volume 101, Number 1, Issued January 1994, U. Schmidt-Erfurth et al., "Photodynamic Therapy of Experimental Melanoma Using Lipoprotein-delivered Benzoporphyrin", pages 89-99, see pages 89-91.	1, 2, 4-11, 13-19, 21-26

INTERNATIONAL SEARCH REPORT

International application No.
PCT/US94/02639

Box I Observations where certain claims were found unsearchable (Continuation of item 1 of first sheet)

This international report has not been established in respect of certain claims under Article 17(2)(a) for the following reasons:

1. ☐ Claims Nos.:
because they relate to subject matter not required to be searched by this Authority, namely:

2. ☒ Claims Nos.: 3, 12, and 20
because they relate to parts of the international application that do not comply with the prescribed requirements to such an extent that no meaningful international search can be carried out, specifically:

said claims were not searchable because they are drawn to methods of using one of the compounds represented by a formula 3 or 4; however, no formula 3 or 4 appears to exist in the instant application. Therefore, it is impossible to judge what compounds would be represented.

3. ☐ Claims Nos.:
because they are dependent claims and are not drafted in accordance with the second and third sentences of Rule 6.4(a).

Box II Observations where unity of invention is lacking (Continuation of item 2 of first sheet)

This International Searching Authority found multiple inventions in this international application, as follows:

Please See Extra Sheet.

1. ☐ As all required additional search fees were timely paid by the applicant, this international search report covers all searchable claims.

2. ☒ As all searchable claims could be searched without effort justifying an additional fee, this Authority did not invite payment of any additional fee.

3. ☐ As only some of the required additional search fees were timely paid by the applicant, this international search report covers only those claims for which fees were paid, specifically claims Nos.:

4. ☐ No required additional search fees were timely paid by the applicant. Consequently, this international search report is restricted to the invention first mentioned in the claims; it is covered by claims Nos.:

Remark on Protest

- ☐ The additional search fees were accompanied by the applicant's protest.
☐ No protest accompanied the payment of additional search fees.

INTERNATIONAL SEARCH REPORT

International application No.
PCT/US94/02639

B. FIELDS SEARCHED

Electronic data bases consulted (Name of data base and where practicable terms used):

APS, CAS ONLINE, MEDLINE

search terms: green porphyrins, benzoporphyrins, eye, ocular, retina, corneal, chemical structure, tumour, blood vessel, angiography

BOX II. OBSERVATIONS WHERE UNITY OF INVENTION WAS LACKING

This ISA found multiple inventions as follows:

This application contains the following inventions or groups of inventions which are not so linked as to form a single inventive concept under PCT Rule 13.1.

Group I, claim(s) 1-18, drawn to a method for treating conditions of the eye including pigmented tumors and unwanted neovasculature.

Group II, claim(s) 19-26, drawn to a method for observing the blood vessels of the eye.

The inventions listed as Groups I-II do not relate to a single inventive concept under PCT Rule 13.1 because, under PCT Rule 13.2, they lack the same or corresponding special technical features for the following reasons:

Each of the above grouped inventions are drawn to an independent methods for using green porphyrins with the first group being broadly drawn to therapeutic uses for the compounds and the second group being drawn to diagnostic uses for the compound.